

Case Report

Bone Marrow Involvement in a Patient with Alpha Heavychain Disease: Response to Tetracycline Treatment

Zahit Bolaman¹, Irfan Yavasoglu¹, Gokhan Sargin¹, Gurhan Kadikoylu¹ and Firuzan Kaçar Doğer²

¹Adnan Menderes University, Faculty of Medicine, Division of Hematology, Aydin, Turkey ²Adnan Menderes University, Faculty of Medicine, Department of Pathology, Aydin, Turkey

Correspondence to: Gokhan Sargin, Internist, Adnan Menderes University Medical Faculty, Division of Hematology, Aydin, Turkey. Tel: +90-256-6121825 Fax: +90-256-2146495. E-mail: <u>gokhan_sargin@hotmail.com</u>

Competing interests: The authors have declared that no competing interests exist.

Published: May 7, 2012 Received: March 4, 2012 Accepted: April 17, 2012 Citation: Mediterr J Hematol Infect Dis 2012, 4(1): e2012034, DOI: 10.4084/MJHID.2012.034 This article is available from: <u>http://www.mjhid.org/article/view/10173</u> This is an Open Access article distributed under the terms of the Creative Commons Attribution License (<u>http://creativecommons.org/licenses/by/2.0</u>), which permits unrestricted use, distribution, and reproduction in any medium, provided the original work is properly cited.

Abstract. A 28-year-old man from East Mediterranean area admitted with abdominal pain, weight loss and diarrhea. Barium x-ray studies showed segmentation, dilatation of bowel loops, mucosal folds thickening and delayed intestinal transit. Histological examination of biopsy specimens revealed villous atrophy and plasmacytic infiltration limited to mucosa and submucosa. Computed tomography showed multiple lymphadenopathy in the abdomen. Serum protein electropheresis and immunoelectropheresis indicated elevated IgA concentration. Bone marrow aspiration and biopsy revealed presence of lymphoplasmacytic infiltration. Immunohistochemical analysis of the intestine, lymph nodes showed positivity for CD45, CD-79, CD-20. After tetracycline treatment the patient's symptoms, abdominal lymphadenopathy and bone marrow infiltration disappeared and IgA concentration decreased to normal levels.

Introduction. Alpha heavy chain disease (α -HCD) was described by Seligmann in 1968.¹ It is also known as "Mediterranean" lymphoma or immunoproliferative small intestinal disease (IPSID). IPSID is evaluated as a form of mucosa-associated lymphoid tissue (MALT) lymphoma.² In WHO classification of lymphoid and hematopoietic tissue, α -HCD is listed in mature B cell neoplasm as a special form of heavy chain disease.³

The classical clinical findings of α -HCD are diarrhea, weight loss and abdominal pain. They may have palpable abdominal masses and exhibiting clubbing.⁴⁻⁶ The majority of the patients with α -HCD have been reported in Mediterranean, Middle Eastern, Africa and Far East. Common demographic properties

of α -HCD are lower socioeconomic status, poor personal hygiene, predominance male sex and a peak age between the first and third decades.^{7,8} There is a relation with Campylobacter jejuni and development of α -HCD.⁹

It is characterized by a diffuse and intense plasma cell infiltrate in the lamina propria of the small bowel mucosa along with the synthesis of abnormal alphaheavy chains without light chains.¹⁰⁻¹³ Anemia, vitamin deficiencies and hypogammaglobulinemia is common. The immunoglobulin A level is generally not increased. Bone marrow involvement of disease such as is very rare.¹⁴ In the current report, we present a case of α - HCD with bone marrow involvement and

Table 1. Laboratory data of the patient on admission

Values	Patient	Normal
Complete Blood		
Count		
White blood cell	22.5x10 ³ /mm3	$4-10 \times 103 / \text{mm}^3$
Neutrophile	$9.5 \text{ x} 10^3 / \text{mm}^3$	1.8-7 x10 ³ /mm ³
Lymphocyte	$12.4 \text{ x} 10^3 / \text{mm}^3$	$0.9-4.4 \text{ x}10^3/\text{mm}^3$
Monocyte	$0.5 \text{ x} 10^3 / \text{mm}^3$	$0.16-8 \text{ x} 10^3 / \text{mm}^3$
Red blood cell	426x10 ³ /mm ³	450-590 x10 ³ /mm ³
Hemoglobin	11.6 g/dL	13.5-17.5 g/dL
Platelets	$361 \text{ x} 10^3 / \text{mm}^3$	150-350 x10 ³ /mm3
Bichemistry		
Blood glucose	95 g/dL	75-115 g/dL
Total protein	5.2 g/dL	5.5-8.0 g/dL
Albumin	2.0 g/dL	3.5-5.5 g/dL
Serum iron	$42 \mu g/dL$	50-150 µg/dL
Serum iron binding	464 µg/dL	250-370 µg/dL
Folic acid	2.7 ng/mL	3.1-17.5 ng/mL
Serological tests	0	0
C-reactive protein	6.3 mg/L	0.08-3.1 mg/L
IgA	1870 mg/dL	60-309 mg/dL
IgG	476 mg/dL	614-1295 mg/dL
IgM	20 mg/dL	53-334 mg/dL
Urine	0	Ū.
D-xylose test/5h	1.2 g	>4.5 g
Stool	-	-
Culture	negative	negative
Smear ova	negative	negative
Smear parasite	negative	negative
Bone marrow	lymphoplasmacytic	no infiltration
	infiltration	

complete clinical response to tetracycline treatment in a young male.

Case Presentation. A 28-year-old man from East Mediterranean area admitted to hematology department with complaints of abdominal pain, diarrhea and weight loss of 25 kg in the last six months. On clinical examination, his blood pressure was 110/70 mmHg and pulse rate was 90 beats/min (regular). He was pale with cachectic appearance. He had clubbing of the fingers, edema and evidence of dehydration. There were no palpable lymph nodes or splenomegaly. The patient's hemoglobin level was 11.6 g/dl, hematocrit level 35.7%, red blood cell count 4.44x10⁶/mm³, platelet count 361x10³/mm³, mean corpuscular volume 80.4 fl mean corpuscular hemoglobin concentration 32.4%, total white blood cells count 22.5×10^3 /mm³(lymphocyte count $12.4 \times 10^{3} / \text{mm}^{3}$), neutrophil 9.5x10³/mm³. Lymphocytosis was observed in the peripheral blood smear. Ervthrocvte sedimentation rate was 90 mm/h. The multiple plasma biochemical abnormalities included albumin 2.0 g/dl, total protein 5.2 g/dl, low plasma potassium 2.9 mmol/L, serum iron was 42 µg/dl and iron binding capacity 464 µg/dl as well as iron saturation 9%. Serum folic acid level was low while cobalamin and zinc levels were normal. Bacteriological, virological and parasitological studies of stools revealed no evidence for specific agents. Chest x-ray was normal

examination showed mild duodenitis. There was no abnormality in colonoscopic examination. Computed tomographic (CT) scans of the abdominal region showed multiple mesenterical lymphadenopathy and thickening of small bowel. Maximal size of lymph nodes were 3 centimetres on CT scan. The samples of duodenal biopsies revealed moderate infiltration by normal appearing plasma cells. Microscopic evaluation of the duodenal biopsy sample revealed no evidence of Helicobacter pylori. The serum IgG, IgA gliadin antibodies and IgA endomysial antibodies were negative. The examination of stool and duodenal aspiration fluid for parasites was normal. The immunological profile was normal except of elevated IgA (Table 1). The increased IgA was polyclonal and an abnormal precipitin line of IgA with no response to light chains was found on immunoelectropheresis. In order to determine the extent of disease and to obtain a diagnostic sample laparoscopy was performed. Histological examination of the excised jejunal biopsy showed subtotal villous atrophy and dense lymphoplasmacytic infiltration limited to mucosa and submucosa (Figure 1). The extensive plasmacytic infiltaration was established in mesenteric lymph nodes. CD 20 were found positive in the mesenteric lymph node (Figure 2). In the immunohistochemical analysis of the intestinal and lymph node biopsy material, LCA, CD-79, CD-20 and IgA were found positive while kappa and lambda heavy chain, IgD and IgM were found negative (Figure 3). Bone marrow biopsy aspiration and revealed diffuse lymphoplasmacytic infiltration (Figure **4**). Malabsorption was confirmed by abnormal D-xylose absorption (urine excretion of D-xylose was 1.20 g/5 h; normal value >4.5 g/5 h). Patient was put on long term treatment with tetracycline regimen (500 mg PO, four time, every day). His symptoms and physical condition improved and diarrhea disappeared at the second week. The patient appeared normal with the exception of clubbing, that was still present at the third month. The lymphocytosis resolved about three months. Follow-up CT of the abdomen showed no abnormality at the sixth month. Serum IgA concentration decreased to normal levels and bone marrow examination performed on the 6th month revealed normal trilineal hematopoiesis without anv evidence of lymphoplasmacytic infiltration. Tetracycline treatment continued as one year, as advised in the literature.4,6 Currently, the patient has been disease-free, in the 8th year after his treatment.

and abdominal x-ray showed air levels in non-dilated

segmentation, dilatation of bowel loops, mucosal folds thickening and delayed intestinal transit. Endoscopic

x-ray

studies

showed

Barium

large

bowel.

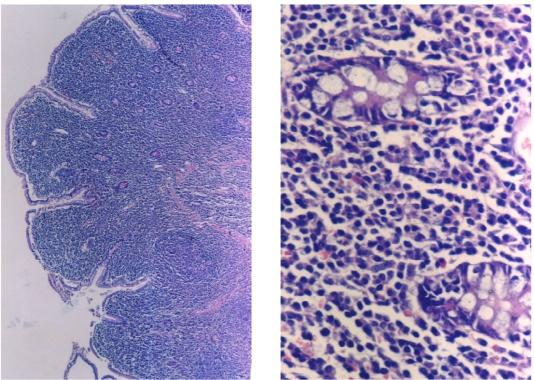

Figure 1. The biopsy sample of the jejunum illustrating complete effacement due to centrocyte like cells and plasma cells in the in mucosa and submucosa (HEx50 and 100)

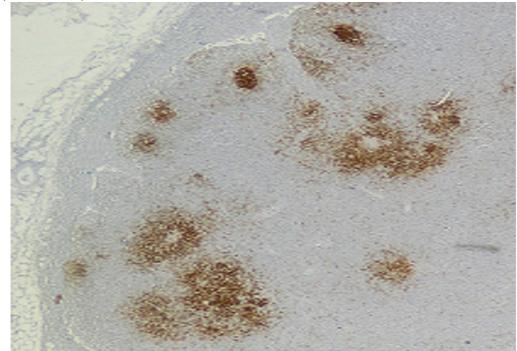

Figure 2. CD 20 staining shows marked positivity of the lymphoid cells noted in the mesenteric lymph node (CD20x100)

Discussion. Alpha-heavy chain disease is frequently seen in Mediterranean countries and Middle East.^{4,10,11} It can involve stomach, colon, liver, peritoneum, periaortic and cervical lymph nodes.¹⁵ The involvement of bone marrow and increase of immunoglobulin A level in α -HCD is very rare.¹⁴ The histological findings of α -HCD have been classified into three distinct stages: Stages A includes mature plasmacytic or lymphoplasmacytic infiltration of mucosal lamina

propria and mesenteric lymph nodes. Stage B has nodular mucosal infiltrates and infiltrate may extend below the muscularis mucosa. The plasma cells frequently are atypical and some immunoblasts are seen. Stage C consist of lymphomatoid masses and a diffuse "immunoblastic" lymphoma with or without the benign appearing lymphoblastic infiltration seen in stage A.¹⁶

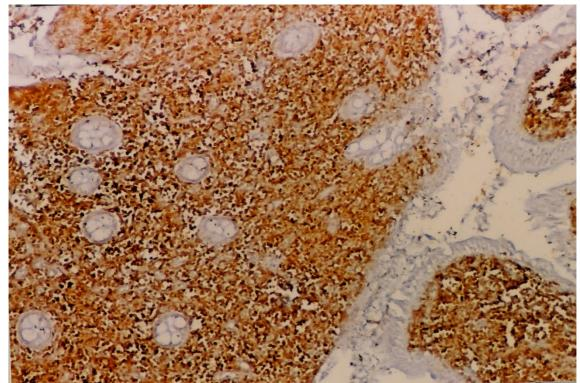

Figure 3. CD 20 staining shows marked positivity of the lymphoid cells noted in the intestinal mucosa (CD20x100)

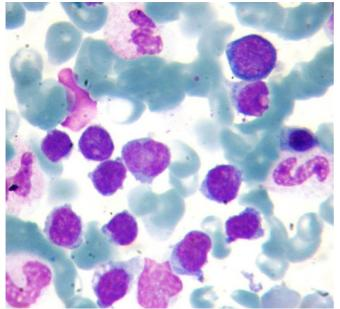

Figure 4. The bone marrow aspirate smear shows markedly increased number of lymphoplasmacytic (MGG stain Oil immersion X1000)

The presented case had some characteristics of α -HCD disease. The dense infiltration of lymphoplasmacytic in the mucosa and submucosa of jejunum and lymph nodes caused chronic diarrhea and abdominal pain. Immunohistochemical staining of intestine revealed CD45 (LCA), CD-79, CD-20 and IgA positivity (**Figure 1 and 2**). D-xylose absorption test in patient confirmed the absorption disorder. In addition, serum electrophoresis indicated the presence of alpha heavy chain without accompanying light

Crohn's disease and Celiac Sprue was thought in differential diagnosis. Serologic assays and clinical presentation was against the diagnosis of Celiac disease. In Crohn's disease, microscopic evaluation reveals neutrophilic infiltration and linear ulceration or fissures that were not present in this patient. No granulomatous disease was noted in the histological examination and parasite ova in stool were not seen. Our patient has no antiendomysial antibody and intraepithelial lymphocytosis. Therefore, we excluded Crohn's disease, Celiac sprue, intestinal tuberculosis and parasitosis. Our patient appeared to belong to stage lesion because of only lymphoplasmocytic Α infiltration in mucosa and submucosa with mesenteric nodes without regard to bone marrow involvement. According to our knowledge; there is no consensus about stage of heavy chain disease with bone marrow involvement. In addition. the elevation of immunoglobulin A level an other interesting feature of presented case.

chains. All these data is supportive of the α -HCD.^{4,17,18}

The treatment modality depends on the extent and histological stage of alpha-heavy chain disease. Because of the frequent presence of small intestinal bacterial overgrowth and progression to malabsorbtion, the recommended treatment for stage A has been broad spectrum antibiotics with or without corticosteroids.¹⁴⁻¹⁹ The average complete remission rate treated with antibiotics is reported to be around 30-70% Treatment duration, was six months, minimally.⁴ Some authors suggest a 3 months additional antibiotic treatment, after

complete remission.¹⁷

Our patient responded to tetracycline at second week of treatment and remained symptom free at the third month of tetracycline treatment. Serum IgA level decreased to normal levels and bone marrow infiltration disappeared at sixth month. The lymphocytosis resolved about three months. Due to the clinical presentations and the clinical responses observed in some patients treated with antibiotics, there has been a significant consideration for an unknown organism as the pathogenic factor for the development of alpha chain disease. Using 16S ribosomal sequence as a target, a recent study by Lecuit et al.⁹ demonstrated Campylobacter jejuni in the intestinal biopsy from patients with IPSID. The organism was also demonstrated by a probe hybridizing to Campylobacter jejuni. Interestingly, one of these patients had a clinical response to antibiotic treatment. We believe the dramatic response to tetracycline therapy noted in our patient fits to the proposed concept of an organism is primarily responsible for this disease. New clinical trials are likely to provide a better understanding of the etiology of alpha chain disease targeted and develop more therapy against Campylobacter jejuni.

In the advanced alpha-heavy chain disease, in stage B and C, recommended treatment consists of antibiotics and different chemotherapeutic drug combinations (such as cylophosphamide, doxorubicine, vincristine, bleomycine, prednisolone, nitrogen mustard, procarbasine) and/or total abdominal radiation. Rambaund and Halphen²⁰ recommended

References:

- Seligmann M. Alpha chain disease: A new immunoglobulin abnormality. Science 1968;162:1396-1397. http://dx.doi.org/10.1126/science.162.3860.1396 PMid:4177362
- 2. Isaacson PG. Gastrointestinal lymphoma. Hum Pathol. 1994;25:1020-1029. <u>http://dx.doi.org/10.1016/0046-</u> 8177(94)90060-4
- Campo E, Swerdlow SH, Haris NL, et al. The 2008 WHO classification of lymhoid neoplasms and beyond: evolving concepts and practical applications. Blood 2011;117:5019-5032. http://dx.doi.org/10.1182/blood-2011-01-293050 PMid:21300984
- Al-Saleem T, Al-Mondhiry H. Immunoproliferative small intestinal disease (IPSID): a model for mature B-cell neoplasms. Blood. 2005;105:2274-2280. <u>http://dx.doi.org/10.1182/blood-2004-07-2755</u> PMid:15542584
- Hermans MMH, Klinkhamer P, Stronkhorst A, et al. Malabsorbtion syndrome in a patient of Mediterranean origin; immunoproliferative small intestinal disease. Neth J Med 2001;58:208-213. <u>http://dx.doi.org/10.1016/S0300-2977(01)00097-</u>3
- Fermand JP, Brouet JC. Heavy chain diseases. Hematol/Oncol Clin North Am 1999;94:1139-1152.
- Khojasteh A, Haghshaness M, Haghighi P. Immunoproliferative small intestinal disease. A "Third-World lesion" N Engl J Med 1983;308:1401-1405.
 - http://dx.doi.org/10.1056/NEJM198306093082309 PMid:6405275
- 8. Akbulut H, Soykan I, Yakaryilmaz F, et al. Five- years Results of the Treatment of 23 patient with immunoproliferative small

first-line antibiotics for early stage patients. Patients without marked improvement after a 6-month course of antibiotic or complete remission within 12 months should be given doxorubicin induced chemotherapy. Up to 69% complete remission rate for stage B and C were reported.^{11,21} In the literature, the information is very limited in alpha-heavy chain disease with bone marrow involvement. Bone marrow involvement is not effective for the treatment of these patients.^{17,18} The bone marrow involvement in alpha-heavy chain disease is very rare. The bone marrow involvement due to alpha-heavy chain disease can be easily differentiated from a number of other disorders presenting with malabsorbtion as there is a typical histopathological view. However, as noted in our patients, it is possible that even in the advanced stage disease antibiotic therapy could be tried as the first line of treatment.

Conclusion. In summary, we present a rare systemic presentation of the alpha-heavy chain disease with bone marrow involvement. This case illustrates that remission may be possible with the administration of antibiotics such as tetracycline. Therefore, it is critical to initiate a larger study with alpha chain disease in order to determine precise etiology and response rate in this disorder.

Acknowledgment. The authors thank Prof Serhan Alkan, Department of Pathology and Laboratory Medicine. Cedars –Sinai Medical Center, USA, for advice and helpful scientific discussion the manuscript.

intestinal disease. Cancer 1997;80:8-14. http://dx.doi.org/10.1002/(SICI)1097-0142(19970701)80:1<8::AID-CNCR2>3.0.CO;2-T

- Lecuit M, Abachin E, Martin A, et al. Immunoproliferative small intestinal disease associated with Campylobacter jejuni. N Engl J Med. 2004;350:239-248. <u>http://dx.doi.org/10.1056/NEJMoa031887</u> PMid:14724303
- Khojasteh A. Immunoproliferative small intestinal disease (IPSID) in third world countries. In:Marsh MH, Immunopathology of the small intestine, New York Wiley, 1987;121-150.
- 11. Nair S, Mathan M, Ramakrishna BS, Mathan VI. Immunoproliferative small intestinal disease in South India: A clinical and immunomorphological study. J Gastroenter&Hepatol 1998;13:1207-1211. PMid:9918427
- 12. Khojasteh A, Haghighi P. Immunoproliferative small intestinal disease: Portrait of a potentially preventable cancer from a the third world. Am J Med 1990;89:483-490. http://dx.doi.org/10.1016/0002-9343(90)90380-V
- 13. Isaacson PG, Dogan A, Price SK, et al. Immunoproliferative small intestinal disease: An immunohistochemical study. Am J Surg Pathol 1989;13:1023-1033. <u>http://dx.doi.org/10.1097/00000478-198912000-00004</u> PMid:2512818
- 14. Nassar VH, Salem PA, Shahid MJ, et al. "Mediterranean abdominal lymphoma" or immunoproliferative small intestinal disease. Part II (pathological aspects). Cancer 1978;41:1340-1354. http://dx.doi.org/10.1002/1097-0142(197804)41:4<1340::AID-CNCR2820410419>3.0.CO;2-0
- 15. Dispenzeri A, Gertz MA. Cryoglobulinemia, heavy chain diseases,

and monoclonal gammopathy-associated disorders. In: Greer JP, Foerster J, Lukens JN, Rodgers GM, Paraskevas F,Glader B (editors.Wintrobe's Clinical Hematology 11 t ed. Lippincott Williams&Wilkins Philadelphia 2004. p.2683-2694. International edition.

- Tabbane F, Mourali N, Cammoun M, et al. Results of laparatomy in immunoproliferative small intestinal disease. Cancer 1988;61:1699-1706.
- 17. Galian A, Lecestre MJ, Scotto J, et alo. Pathological study of alpha heavy chain, with special emphasis on evaluation. Cancer 1977;36:2081-2101. <u>http://dx.doi.org/10.1002/1097-0142(197705)39:5<2081::AID-CNCR2820390526>3.0.CO;2-E</u>
- Arista-Nasr J, Gonzalez-R MA, Mantilla-Morales A, et al. Immunoprolifertive small intestinal disease in Mexica. J Clin Gastroenterol 1994;18:67-71. <u>http://dx.doi.org/10.1097/00004836-199401000-00016</u>
- 19. Rambaud J-C, Brouet J-C, Seligmann M. Alpha chain disease and

related lymphoproliferative disorders. In: Ogra PL, Mestecky J, Lamm ME, Strober W, McGhee JR, Bienenstock J, eds. Handbook of mucosal immunology. San Diego, Calif.: Academic Press, 1994:425-433.

- 20. Ben-Ayed F, Halphen M, Najjar T. Treatment of alpha-heavy chain disease. Results of a prospective study in 21 Tunisian patients Tunisian-French Intestinal Lymphoma Study Group. Cancer 1989;63:1251-1256. <u>http://dx.doi.org/10.1002/1097-0142(19890401)63:7<1251::AID-CNCR2820630704>3.0.CO;2-H</u>
- Rambaud J, Halphen M. Immunoproliferativesmall intestinal disease (IPSID): relationships with alpha-chain disease and "Mediterranean" lymphomas. Gastoenterol Int. 1989;2:33-41.
- 22. O'Keefe SJD, Winter TA, Newton KA, et al. Severe malnutrition associated with α-heavy chain disease: response to tetracycline and intensive nutritional support. Am J Gastroenterol 1988;83:995-1001. PMid:3414653