

MEDITERRANEAN JOURNAL OF HEMATOLOGY AND INFECTIOUS DISEASES www.mjhid.org ISSN 2035-3006

Case report

Tacrolimus Associated Posterior Reversible Encephalopathy Syndrome – A Case Series and Review

Susmitha Apuri¹, Kristin Carlin¹, Edward Bass², Phuong Thuy Nguyen³ and John N. Greene⁴

Correspondence to: John N. Greene, M.D. F.A.C.P. Chief, Infectious Diseases and Hospital Epidemiologist, Moffitt Cancer Center. Professor of Internal Medicine & Oncological Sciences. University of South Florida College of Medicine, 12902 Magnolia Drive, FOB-3, Tampa, Florida 33612-9497, USA. Tel.: (813) 745-8565, Fax: (813) 745-8468. E-mail: john.greene@moffitt.org

Competing interests: The authors have declared that no competing interests exist.

Published: February 18, 2014 Received: August 30, 2013 Accepted: January 7, 2014

Citation: Mediterr J Hematol Infect Dis 2014, 6(1): e2014014, DOI: 10.4084/MJHID.2014.014

This article is available from: http://www.mjhid.org/article/view/12053

This is an Open Access article distributed under the terms of the Creative Commons Attribution License (http://creativecommons.org/licenses/by/2.0), which permits unrestricted use, distribution, and reproduction in any medium, provided the original work is properly cited.

Abstract. Tacrolimus is an immunosuppressive drug mainly used to lower the risk of transplant rejection in individuals who are post solid organ or hematopoietic transplantation. It is a macrolide which reduces peptidyl-propyl isomerase activity and inhibits calcineurin, thus inhibiting T-lymphocyte signal transduction and interleukin-2 (IL-2) transcription. It has been associated with Posterior Reversible Encephalopathy Syndrome (PRES), a disease of sudden onset that can present as a host of different symptoms, depending on the affected area of the brain. While infectious causes of encephalopathy must always be entertained, the differential diagnosis should also include PRES in the appropriate context. We report three cases of PRES in patients with acute myeloid leukemia (AML) placed on tacrolimus after receiving a bone marrow transplant (BMT). The focus of this review is to enhance clinical recognition of PRES as it is related to an adverse effect of Tacrolimus in the setting of hematopoietic transplantation.

Introduction. Tacrolimus is a macrolide lactone derived from the bacteria Streptomyces tsukubaensis, which is used in the treatment of various immunemediated disorders. This drug binds with cyclosporine to form a drug-receptor complex. This complex then

competitively binds to and inhibits calcineurin. It functions by inhibiting the transcription of Interleukin-2 (IL-2) by T-helper lymphocytes, as well as inhibiting T-helper lymphocyte growth and proliferation. ¹⁷⁻¹⁸ Unfortunately, tacrolimus is associated with renal and

¹ Internal and Hospital Medicine, Moffitt Cancer Center, University of South Florida College of Medicine, 12902 Magnolia Drive, Tampa, Florida 33612-9497, USA

² Department of Neurology, Moffitt Cancer Center, University of South Florida College of Medicine, 12902 Magnolia Drive, Tampa, Florida 33612-9497, USA

³ Department of Infectious Diseases. University of South Florida College of Medicine, 12902 Magnolia Drive, Tampa, Florida 33612-9497, USA

⁴ Infectious Diseases and Hospital Epidemiologist, Moffitt Cancer Center, University of South Florida College of Medicine, 12902 Magnolia Drive, FOB-3, Tampa, Florida 33612-9497, USA

neural toxicity, among its other side effects of immunosuppression. One of the more uncommon presentations of neurotoxicity is posterior reversible encephalopathy syndrome (PRES). PRES was initially described by Hinchey et al1 in 1996 as a clinical neuroradiological entity. It is characterized by generalized seizures, headache, vision changes, coma, paresis, hemianopsia, nausea, altered mental status, and/or focal neurological deficits.2 There are varying reports of neurotoxicity related to tacrolimus ranging from 7 to 32% in solid organ transplants (SOT). 47 The overall incidence of PRES occurs in 0.5%-5% of SOT recipients and is most commonly associated with tacrolimus.⁵⁰ We are describing 3 cases of neurotoxicity related to tacrolimus in the hematopoietic transplant population.

Patient One. Our patient is a 36-year-old white female with a history of AML, who underwent allogeneic BMT 41 days prior to the onset of her neurologic symptoms. Her posttransplant course was complicated by mild graft versus host disease (GVHD) of the gastrointestinal tract and skin, for which she was placed on tacrolimus on day 16. On day 29, she was prophylactic started trimethoprimalso on sulfamethoxazole (TMP-SMX) for pneumocystis jiroveci pneumonia (PCP). Additionally, she was diagnosed with cytomegalovirus (CMV) reactivation and BK virus hemorrhagic cystitis. She was placed on valgancyclovir (day 19) and Cidofovir (day 27) respectively. She subsequently developed acute renal

failure with creatinine levels peaking at 3.7 mg/dL and BUN peaking at 88 mg/dL on day 34. Cidofovir was presumed to be the likely causative agent for the acute kidney injury; although she had recently been placed on multiple additional nephrotoxic agents, including the aforementioned tacrolimus, TMP-SMX, and pyridium.

On day 41, she presented with sudden onset of altered mental status manifesting as staring into space and right gaze preference. Tonic-clonic activity, incontinence, or tongue biting was not observed, but concern was raised for new onset of seizures given the episode of unresponsiveness with fixed gaze. She was started on treatment with 2 mg of intravenous lorazepam (AtivanTM) and 500 mg of levetiracetam (KeppraTM). She underwent imaging of the brain with a non-contrast computed tomography (CT). The CT scan did not demonstrate any acute findings. A noncontrast magnetic resonance imaging (MRI) was then obtained. The MRI study showed increased FLAIR and T2 signal in the cortex of the infero-posterior, posterior temporal and occipital lobe with absence of diffusion abnormality consistent with PRES (Figure 1). An EEG was negative for epileptiform activity. Cerebrospinal fluid analysis was performed for possible encephalitis as well as lepto-meningeal recurrence with negative results.

Interestingly, the patient was taken off of tacrolimus on day 34 at the onset of acute renal failure, prior to the onset of PRES. The tacrolimus levels were within the desired range of 10-15 ng/ml throughout this course.

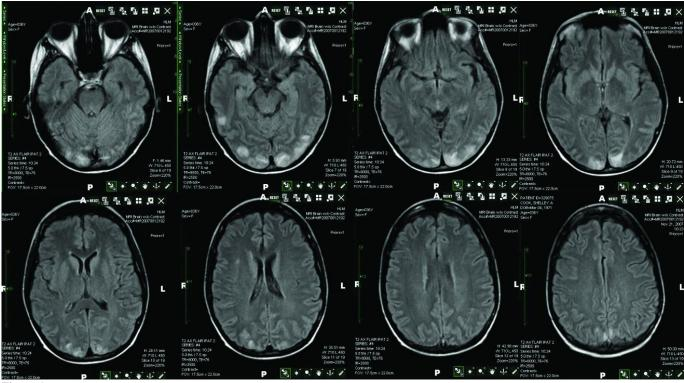

Figure 1.

She was switched to sirolimus one week after the onset of PRES, maintaining serum levels within the desired range of 8-12 ng/ml. At this time her neurological symptoms had improved although not completely resolved. Three weeks following the diagnosis of PRES, a repeat MRI with gadolinium was performed showing resolution of the posterior areas and a small focus on FLAIR in the right frontal lobe. Levetiracetam was discontinued and sirolimus was maintained. The patient was followed for an additional year. She had a complete recovery from this event. No additional seizures or new neurological findings occurred during this time.

Patient Two. Altered mental status and severe headache developed in a 54 year old female, previously diagnosed with acute myeloid leukemia, four weeks after admission for high dose chemotherapy followed by matched unrelated donor stem cell transplant. Following her conditioning chemotherapy, which consisted of busulfan and fludarabine and subsequent bone marrow transplant, she developed a nodular pneumonia thought to be fungal in nature but culture negative by bronchoscopy specimens. During this time, the patient was on tacrolimus for graft versus host disease prophylaxis. This was started 25 days prior to the onset of mental status changes. Tacrolimus levels were maintained in a therapeutic target range of 10-15ng/ml during this time frame. On day 27 of the admission, she complained of severe headache which was followed by confusion. Also of note, the patient developed accelerated hypertension in the 48 hours surrounding the episode of confusion. Neither visual disturbance nor seizure activity was noted. Prior to this event, the patient was fairly normotensive with a systolic blood pressure range of 120-130 mmHg. At the peak of confusion, she was noted to have blood pressure of 188/90 mmHg. Calcium channel blocker therapy was then started and normotension was achieved.

Cranial T2-weighted MRI showed increased FLAIR and signal in the left and right cerebellar hemispheres that did not enhance or show restricted diffusion. There was also increased flair signal in the left and right posterior parietal occipital cortex consistent with posterior reversible leukoencephalopathy. Tacrolimus was discontinued and mycophenaolate mofetil was initiated. Within 24 hours of discontinuation of the tacrolimus, the neurologic symptoms began to resolve and the patient was again normotensive. Subsequent to this, she did develop grade II graft versus host disease of skin requiring high dose steroids and sirolimus was then added to the regimen. Because of the concern for potential worsening of the nodular pneumonia, steroid taper was initiated as soon as clinically feasible.

Ultimately, she recovered and was discharged from the hospital in stable condition, with resolution of all neurologic findings.

Patient Three. Our third patient with a history of AML, refractory to chemotherapy, underwent a matched unrelated donor BMT. On transplant day 2, the patient was started on tacrolimus for graft versus host prophylaxis. Tacrolimus levels were maintained between 15.2 ng/ml and 17.3 ng/ml. Concurrently, she was found to have confusion, visual hallucinations, headaches, gait disturbances, nausea and vomiting. CT scan of the head showed no acute findings. These complaints were soon attributed to hyponatremia of 121mEq/L. As the sodium was gently corrected, her mental status returned to normal baseline within three days.

On transplant day 6, the patient again developed neurologic changes including visual disturbances, cerebellar ataxia, and headache. The visual disturbance consisted of seeing flashing lights as well as the inability to distinguish faces or colors. She had labile blood pressure throughout the hospital stay with systolic blood pressures ranging from 120mmHg to 180mmHg. CT scan of the head showed decreased attenuation in the bilateral mesial aspect of posterior parietal cortex as well as occipital cortex. MRI showed new areas of increased signal on the cortical gyral surfaces of both occipital lobes and portions of the temporal lobes. There was no diffusion restriction. There was no evidence of hemorrhage or acute stroke. These findings were consistent with PRES. EEG showed moderately severe slowing of the background rhythm, consistent with encephalopathy. There was no evidence of focal abnormalities or epileptiform discharges.

Given the diagnosis of PRES, the tacrolimus was discontinued cyclosporine and mycophenalate mofetil were initiated. By the time of her discharge on transplant day 20, her mental status improved significantly however she was left with a broad based gate. This was thought to be due to busulfan toxitcity. Mycophenalate mofetil was discontinued once engrafted and rapamune initiated. Cyclosporine was continued upon discharge. On day 46, she was readmitted to the hospital with alteration in mental status, hyponatremia and was found to have GVHD grade 1 of the duodenum and Grade 1-2 GVHD of the rectum. Infectious work up was negative as a cause of encephalopathy. During this admission, the patient remained normotensive. Repeat MRI showed evidence of recurrent PRES and was thought to be now related to cyclosporine. Unfortunately, the patient continued to decline and enrolled in hospice services, dying shortly thereafter.

Discussion. AML is a disease of the bone marrow where abnormal cancer cells grow rapidly and replace marrow. This process increases susceptibility for bone pain, bleeding and infections, anemia and recurrent fevers. Initial treatment almost always consists of chemotherapy regimen, such as duanorubicin and cytarabine. BMT is an option often reserved for chemotherapy failure. Three distinct modalities of BMT include autologous transplant, allogeneic transplant and umbilical cord transplant. In allogeneic transplant, hematopoietic stem cells are collected from a donor and ultimately infused into a patient after high-dose chemotherapy. Complications from this procedure include immunosuppression, anemia, bleeding, fever, and infections as well as rejection or GVHD.¹⁹

The primary role of tacrolimus (also FK-506, or Fujimycin) is to prevent GVHD in the post-allogeneic solid organ transplant patient. In recent years, it has been increasingly used as an immunosuppressive agent in hematopoietic stem cell transplantation as well. Neurotoxicity secondary to tacrolimus has been well described, particularly in solid organ transplant recipients.¹⁵

PRES, as the name suggests, is a constellation of symptoms associated with vasogenic edema, most commonly, of the posterior cerebral vasculature, often affecting the parietaloccipital region. Other vascular territories can also be affected in PRES, such as the posterior portion of frontal lobe and temporal lobe.²³ The abnormalities primarily affect white and gray matter, but the cortex can also be involved. Although

the diagnosis may be suggested by CT, MRI of the brain is the most sensitive diagnostic tool.³ Distinguishing between vasogenic edema in PRES and cytotoxic edema in the setting of cerebral ischemia can be reliably determined by diffusion weighted MR imaging.⁴⁶ PRES is typically a reversible phenomenon, as indicated by the name, but if not recognized early and treated appropriately, permanent brain injury may ensue.⁸ Many agents and etiologies have been linked to PRES (**Table 1**).

PRES is an increasingly recognized neurologic disorder with characteristic image findings. Clinically, its presentation can be variable and the differential is wide (Table 2). The pathophysiology of PRES still remains unclear. The mechanism of action Tacrolimus induced PRES may be similar Cyclosporine. Neurotoxicity associated with Cyclosporine was thought to be facilitated by hypomagnesemia, hypocholesterolemia, hypertension and the vasoactive agent endothelin.⁵³ Cyclosporine is also believed to exacerbate hypertension by inhibiting nitric oxide production.⁵⁴ The mechanism of cellular injury is thought to be secondary to mitochondrial dysfunction as the symptoms of Cyclosporine induced neurotoxicity and mitochondrial encephalopathy appear to be similar.⁵⁵ Schwartz et al assessed sixteen patients by evaluating the factors responsible for the neurotoxic effects of Cyclosporine using neuroimaging as well as clinical and laboratory data. The only major with neurotoxic effects associated Cyclosporine was systemic hypertension although thrombocytopenia, microangiopathic hemolytic anemia and hypoalbuminemia are common.⁵⁶ The syndrome

Table 1. Common causes of PRES

Medications	Chemotherapy agents	Cytokines and Immunoglobulin's	Others
Linezolid ²⁰	Cyclosporine ^{4,5}	Rituximab ³⁷	Blood transfusion ⁴⁴
Antiretroviral ²¹	Cisplatin ²⁹	Infliximab ³⁸	IV contrast agents ²³
Erythropoietin ²²	Oxaliplatin ³⁰	Interferon-alpha ³⁹	Hypertension ²³
Cocaine ²³	Carboplatin ³¹	Interleukin-2 ⁴⁰	Pre-eclampsia ²³
Ephedra ²⁴	Gemcitabine ²⁹	Etanarcept ⁴¹	Eclampsia ²³
Lysergic acid	Cytarabine ³²	Anti-lymphocyte	Tumor lysis syndrome ⁸
Amide ²⁵	Methotrexate ³³	globulin ⁴²	Sepsis ⁸
Carbamazepine ²⁶	Vincristine ³⁴	Tacrolimus ^{1,23}	SLE*23
Intravenous	Irinotecan	Sirolimus ⁴³	TTP* ²³
Caffeine ²⁷	Hydrochloride ³⁵		ITP* ²³
Corticosteroids ^{23,28}	Bevazicumab ³⁵		Anti-depressants ⁸
	Sunitinib ³⁶		Renal Failure ⁸

^{*}SLE = Systemic lupus erthythematosus; TTP = Thrombotic thrombocytopenic purpura; ITP = Idiopathic thrombocytopenic purpura.

Table 2. Differential Diagnosis of PRES:

Emergent- Ischemia, Thrombosis, Mass effect, Hemorrhage, Hydrocephalus, Seizures, Trauma.		
Infectious- Encephalitis, HIV*, PML*, SSPE*, Toxoplasmosis, Neurosyphilis, Septic		
Cerebral Embolism ,Rubella, Lyme Disease.		
Inflammatory- SLE*, Scleroderma, Vasculitis, Multiple sclerosis.		
Other- Toxic white matter demyelination, Adrenoleukodystrophy, Uremic encephalopathy.		

^{*}HIV-Human Immunodeficiency Virus; PML=Progressive Multifocal Leukoencephalopathy; SSPE=Subacute Sclerosing Panencephalitis; SLE=Systemic Lupus erythematosus⁴⁵

is likely initiated by a breakdown in the blood brain barrier leading to a leakage of fluid into the interstitium of the brain tissue and the development of vasogenic edema.⁹ In addition, immunosuppressant drugs exert cytotoxic effects on the vascular endothelium. [10,11] It is unknown whether vasospasm plays a clear role in the genesis of local ischemia.¹² Sympathetic innervation regulates the vessels of the brain during acute elevations in blood pressure. Because auto-regulatory mechanisms are dependent on the neurogenic response, the more poorly innervated areas in the posterior circulation are more vulnerable to increased blood pressure. 12,13 As PRES may occur in patients with hypertensive encephalopathy where the limits of autoregulation are exceeded, hypertension has been suggested as a potential risk factor for neurotoxicity induced by tacrolimus and other drug related cases of PRES. It is important to exclude unrecognized increases in blood pressure that can be overlooked or occur in the outpatient setting. Two of our three patients were hypertensive surrounding the PRES event and a careful review of the chart records failed to show any elevations in the third case.

Unfortunately, immune suppressant blood levels do not appear to correlate with severe neurotoxicity or PRES, but discontinuation or change in the offending immunosuppressant can lead to clinical improvement. Grimbert et al reported significant levels of Tacrolimus in the CSF which suggests that this molecule can cross the blood brain barrier. Demyelination was noted in two cerebral biopsies associated with leukoencephalopathy in patients who underwent liver and lung transplantation.⁵⁷

Immune challenges post-transplant (i.e. transplant rejection, GVHD), effects of chemotherapy, and the risks of infection in the immunosuppressed state may further contribute to toxicity. Clearly, a balance exists between adequate immunosuppression and infection risk. The diagnosis of tacrolimus-associated PRES was made by the following criteria: (1) characteristic clinical findings (headache, mental status changes, seizures, visual abnormalities and/or focal neurological deficits) with the exclusion of other possible causes (i.e. infection, metabolic disturbances and structural neurological lesions) and (2) characteristic findings of subcortical white matter lesions on CT or MRI of the brain. The structural region of the possible causes of the structural of the brain.

Our patients presented with classic MRI findings of PRES at the onset of symptoms, and had appropriate response to treatment in the expected timeframe. Patients affected by PRES may experience some or all of the following: visual disturbances, altered mental status, seizures, and headaches. Of note, the association

of hypertension with PRES is well reported; however is not always a component of PRES in patients on immunosuppressive therapy. 49

These cases demonstrate the challenge of understanding the pathophysiology of PRES, since tacrolimus use would appear to be the main contributor. However, in the first case, PRES did not appear until four days after this medication was withheld secondary to acute renal failure. Although subtherapeutic levels of immunosuppressants have been reported as causing PRES, observations of the onset of this disease at the time of declining levels is seemingly paradoxical. There exists the possibility of delayed onset of symptoms, or perhaps the confounding factor was related to the acute renal failure itself. Proteinuria and hypoalbuminemia are known to be associated contributors to the development of PRES. The time course of developing PRES from the onset of beginning immunosuppressant therapy is particularly variable; therefore, the development of PRES, even while maintaining therapeutic levels, is not surprising.

In addition, our third patient had recurrent PRES with the second event likely related to cyclosporine. Interim images had revealed resolution of PRES once the offending Tacrolimus had been discontinued. Cyclosporine was subsequently initiated maintained the therapeutic in target Cyclosporine has been reported in the literature to be an inciting factor in PRES events.⁵¹ There have been published case reports documenting recurrent episodes of PRES with varying inciting factors.⁵²

Conclusions. Tacrolimus-associated PRES is an uncommon, but serious complication after BMT, especially with matched-unrelated or mismatched transplants, where higher levels of immunosuppression are required to prevent rejection. It should also be noted that supratherapeutic levels of tacrolimus need not be present to cause a PRES event.⁴⁸

This syndrome should be promptly recognized as it is potentially reversible and generally responds to withholding or decreasing the dose of tacrolimus in addition to controlling hypertension and seizures.

Although there are common yet heterogeneous etiologies that surround the onset of PRES, more research into the mechanisms surrounding PRES is needed to understand this disease process. The compilation of these diseases and a study of the time course of the patient's history leading up to and during the presentation of PRES may better elucidate the means by which we treat and diagnose this disease.

References:

- Hinchey J, Chaves C, Appignani B, et al. A reversible posterior leukoencephalopathy syndrome. N Engl J Med. 1996; 334: 494-500. http://dx.doi.org/10.1056/NEJM199602223340803
- Hodnett P, Coyle J, O_Regan K, Maher MM, Fanning N. PRES (posterior reversible encephalopathy syndrome), a rare complication of tacrolimus therapy. Emerg Radiol. 2009; 16: 493-496. http://dx.doi.org/10.1007/s10140-008-0782-6
- Nakamura M, Fuchinoue S, Sato S, et al. Clinical and radiological features of two cases of tacrolimus-related posterior leukoencephalopathy in living related liver transplantation.
 Transplant Proc. 1998; 30: 1477-1478. http://dx.doi.org/10.1016/S0041-1345(98)00323-6
- Jarosz JM, Howlett DC, Cox TC, Bingham JB. Cyclosporinerelated reversible posterior leukoencephalopathy: MRI. Neuroradiology. 1997; 39: 711-715. http://dx.doi.org/10.1007/s002340050492
- Saeed B, Abou-Zor N, Amer Z, Kanani I, Hilal M. Cyclosporin-A induced posterior reversible encephalopathy syndrome. Saudi J Kidney Dis Transpl 2008; 19: 439-442.
- Bartynski WS. Posterior reversible encephalopathy syndrome, part
 Fundamental imaging and clinical features. Am J Neuroradiol. 2008; 29: 1036-1042. http://dx.doi.org/10.3174/ajnr.A0928
- Feske SK. Posterior reversible encephalopathy syndrome: a review. Semin Neurol. 2011; 31(2):202-215. http://dx.doi.org/10.1055/s-0031-1277990
- Hedna VS, Stead LG, Bidari S, Patel A, Gottipati A, et al. Posterior reversible encephalopathy syndrome (PRES) and CT perfusion changes. Int J Emerg Med. 2012; 5:12. http://dx.doi.org/10.1186/1865-1380-5-12
- Provenzale JM, Petrella JR, Cruz LC Jr, Wong JC, Engelter S, Barboriak DP. Quantitative assessment of diffusion abnormalities in posterior reversible encephalopathy syndrome. Am J Neuroradiol 2001; 22: 1455-1461.
- Dinsdale HB, Robertson DM, Haas RA. Cerebral bloodflow in acute hypertension. Arch Neurol 1974; 31: 80-87. http://dx.doi.org/10.1001/archneur.1974.00490380028002
- 11. Johansson BB. The blood-brain barrier and cerebral blood flow in acute hypertension. Acta Med Scand Suppl 1983; 678:107-112.
- Edvinsson L, Owman C, Sjo berg NO. Autonomic nerves, mast cells, and amine receptors in human brain vessels. A histochemical and pharmacological study. Brain Res 1976; 115: 377-393. http://dx.doi.org/10.1016/0006-8993(76)90356-5
- Beausang-Linder M, Bill A. Cerebral circulation in acute arterial hypertension - protective effects of sympathetic nervous activity. Acta Physiol Scand 1981; 111: 193-199. http://dx.doi.org/10.1111/j.1748-1716.1981.tb06724.x
- 14. Bartynski WS. Posterior Reversible Encephalopathy Syndrome, Part 1: Fundamental Imaging and Clinical Features. Am J Neuroradiol 2008; 29(6): 1036-1042. http://dx.doi.org/10.3174/ajnr.A0928
- Hodnett P, Coyle J, O'Regan K, Maher MM, Fanning N. PRES (posterior reversible encephalopathy syndrome), a rare complication of tacrolimus therapy. Emerg Radiol. 2009; 16(6):493-496. http://dx.doi.org/10.1007/s10140-008-0782-6
- Wong R, Beguelin GZ, de Lima M, Giralt SA, Hosing C, Ippoliti C, Forman AD, Kumar AJ, Champlin R, Couriel D. Tacrolimus-associated posterior reversible encephalopathy syndrome after allogeneic haematopoietic stem cell transplantation. Br J Haematol. 2003; 122(1):128-134. http://dx.doi.org/10.1046/j.1365-2141.2003.04447.x
- 17. Wiederrecht G, Lam E, Hung S, Martin M, Sigal N. The mechanism of action of FK-506 and cyclosporine A. Ann N Y Acad Sci. 1993; 696:9-19. http://dx.doi.org/10.1111/j.1749-6632.1993.tb17137.x
- Schreiber SL, Crabtree GR. The mechanism of action of cyclosporine A and FK506. Immunol Today. 1992; 13(4):136-142. http://dx.doi.org/10.1016/0167-5699(92)90111-J
- Acute Myeloid Leukemia. U.S. National Library of Medicine, January 2001. Available at: http://www.ncbi.nlm.nih.gov/pubmedhealth/PMH0001569/ Accessed February 13, 2013.
- Nagel S, Kohrmann M, Huttner HB, Storch-Hagenlocher B, Schwab S. Linezolid induced posterior reversible leukoencephalopathy syndrome. Arch Neurol 2007; 64(5): 746-

- 748. http://dx.doi.org/10.1001/archneur.64.5.746
- Ridolfo AL, Resta F, Milazzo L, et al. Reversible posterior leukoencephalopathy syndrome in 2 HIV-infected patients receiving antiretroviral therapy. Clin Infect Dis. 2008; 46(2):e19-22 http://dx.doi.org/10.1086/524740
- Delanty N, Vaughan C, Frucht S, Stubgen P. Erythropoietinassociated hypertensive Posterior leukoencephalopathy. Neurology 1997; 49(3): 686-689. http://dx.doi.org/10.1212/WNL.49.3.686
- McKinney AM, Short J, Truwit CL, et al. Posterior reversible encephalopathy syndrome: incidence of atypical regions of involvement and imaging findings. Am J Roentgenol 2007; 189(4): 904-912. http://dx.doi.org/10.2214/AJR.07.2024
- Moawad FJ, Hartzell JD, Biega TJ, Lettieri CJ. Transient blindness due to posterior reversible encephalopathy syndrome following ephedra overdose. South Med J 2006; 99(5):511-514. http://dx.doi.org/10.1097/01.smj.0000215739.90211.3b
- Legriel S, Bruneel F, Spreux-Varoquaux O, et al. Lysergic acid amide-induced posterior reversible encephalopathy syndrome with status epilepticus. Neurocrit Care 2008; 9(2):247-252. http://dx.doi.org/10.1007/s12028-008-9096-5
- Furuta N, Fujita Y, Sekine A, Ikeda M, Okamoto K. Reversible posterior leukoencephalopathy syndrome associated with carbamazepine-induced hypertension. Rinsho Shinkeigaku 2009; 49(4): 191-193. https://dx.doi.org/10.5692/clinicalneurol.49.191
- Ortiz GA, Bianchi NA, Tiede MP, Bhatia RG. Posterior reversible encephalopathy syndrome after intravenous caffeine for postlumbar puncture headaches. Am J Neuroradiol 2009; 30(3): 586-587. http://dx.doi.org/10.3174/ajnr.A1321
- McKinney AM, Short J, Truwit CL, et al. Posterior reversible encephalopathy syndrome: incidence of atypical regions of involvement and imaging findings. Am J Roentgenol 2007; 189(4): 904-912. http://dx.doi.org/10.2214/AJR.07.2024
- Kwon EJ, Kim SW, Kim KK, Seo HS, Kim DY. A case of gemcitabine and cisplatin associated posterior reversible encephalopathy syndrome. Cancer Res Treat 2009; 41(1): 53-55. http://dx.doi.org/10.4143/crt.2009.41.1.53
- Nagata Y, Omuro Y, Shimoyama T, et al. A case of colon cancer with reversible posterior leukoencephalopathy syndrome following 5-FU and oxaliplatin (FOLFOX regime). Gan To Kagaku Ryoho 2009; 36: 1163-1166.
- 31. Vieillot S, Pouessel D, de Champfleur NM, Becht C, Culine S. Reversible posterior leukoencephalopathy syndrome after carboplatin therapy. Ann Oncol 2007; 18: 608-609. http://dx.doi.org/10.1093/annonc/mdl436
- Saito B, Nakamaki T, Nakashima H, et al. Reversible posterior leukoencephalopathy syndrome after repeat intermediate-dose cytarabine chemotherapy in a patient with acute myeloid leukemia.
 Am J Hematol 2007; 82: 304-306. http://dx.doi.org/10.1002/ajh.20772
- Dicuonzo F, Salvati A, Palma M, et al. Posterior reversible encephalopathy syndrome associated with methotrexate neurotoxicity: conventional magnetic resonance and diffusionweighted imaging findings. J Child Neurol 2009; 24: 1013-1018. http://dx.doi.org/10.1177/0883073809332705
- Hualde Olascoaga J, Molins Castiella T, Souto Hernandez S, et al. Reversible posterior leukoencephalopathy: report of two cases after vincristine treatment. An Pediatr (Barc) 2008; 68(3): 282-285. http://dx.doi.org/10.1157/13116711
- Allen JA, Adlakha A, Bergethon PR. Reversible posterior leukoencephalopathy syndrome after bevacizumab/FOLFIRI regimen for metastatic colon cancer. Arch Neurol 2006; 63(10): 1475-1478. http://dx.doi.org/10.1001/archneur.63.10.1475
- Cumurciuc R, Martinez-Almoyna L, Henry C, Husson H, de Broucker T. Posterior reversible encephalopathy syndrome during sunitinib therapy. Rev Neurol (Paris) 2008; 164(6-7): 605-607. http://dx.doi.org/10.1016/j.neurol.2008.03.007
- Zito JA, Lee CC, Johnson S, Singer A, Vacirca J. Reversible posterior leukoencephalopathy syndrome after rituximab. Am J Emerg Med 2010; 28(4): 537.e1-537.e2.
- Zamvar V, Sugarman ID, Tawfik RF, Macmullen-Price J, Puntis JW. Posterior reversible encephalopathy syndrome following infliximab infusion. J Pediatr Gastroenterol Nutr 2009; 48(1): 102-105. http://dx.doi.org/10.1097/MPG.0b013e31818aedb4
- 39. Kamar N, Kany M, Bories P, et al. Reversible posterior

- 40. Karp BI, Yang JC, Khorsand M, Wood R, Merigan TC. Multiple cerebral lesions complicating therapy with interleukin-2. Neurology 1996; 47: 417-424. http://dx.doi.org/10.1212/WNL.47.2.417
 41. Kastrup O, Diener HC. TNF-antagonist etanercept induced
- Kastrup O, Diener HC. TNF-antagonist etanercept induced reversible posterior leukoencephalopathy syndrome. J Neurol 2008; 255(3): 452-453. http://dx.doi.org/10.1007/s00415-008-0732-y
- Greaves P, Oakervee H, Kon SS, Jones R, Farah N. Posterior reversible encephalopathy syndrome following anti-lymphocyte globulin treatment for severe aplastic anemia. Br J Haematol 2006;134(3): 251. http://dx.doi.org/10.1111/j.1365-2141.2006.06157.x
- Bodkin CL, Eidelman BH. Sirolimus-induced posterior reversible encephalopathy. Neurology 2007;68(23): 2039-2040. http://dx.doi.org/10.1212/01.wnl.0000264428.76387.87
- 44. Huang YC, Tsai PL, Yeh JH, Chen WH. Reversible posterior leukoencephalopathy syndrome caused by blood transfusion: a case report. Acta Neurol Taiwan 2008; 17: 258-262.
- 45. Siebert E, Liman T, Bohner G. Differential diagnoses in posterior reversible encephalopathy syndrome (PRES) a critical reassessment of falsely positive diagnosed cases: European Society of Radiology 2011. Available at: http://ipp.myesr.org/esr/ecr2011/index.php?v=posterd&poid=100468&ippwwwsid=9q9us9eogkb09is7geptmj7h86 Accessed February 13, 2013.
- Covarrubias Diego J, Luetmer Patrick H, Campeau Norbert G. Posterior reversible encephalopathy syndrome: prognostic utility of quantitative diffusion-weighted MR images. AJNR Am J Neuroradiol 2002; 23:1038-1048.
- 47. Wu Qisi, Marescaux Christian, Wolff Valerie, Jeung Mi-Young, Kessler Romain, Lauer Valerie, Chen Yangmei. Tacrolimus-Associated Posterior Reversible Encephalopathy Syndrome after Solid Organ Transplantation. Eur Neurol 2010;64:169-177. http://dx.doi.org/10.1159/000319032
- 48. Hammerstrom Aimee, Howell Joshua, Gulbis Alison, Rondon Gabriela, Champlin Richard, Popat Uday. Tacrolimus-Associated posterior reversible encephalopathy syndrome in hematopoietic

- allogenic stem cell transplantation. Am. J. Hematol 2013; 88:301-305. http://dx.doi.org/10.1002/ajh.23402
- Staykov Dimitre, Schwab Stefan. Posterior reversible encephalopathy syndrome. Journal of Intensive Care Medicine 2012;27(1):11-24. http://dx.doi.org/10.1177/0885066610393634
- Barbas A.S., Rege A.S., Castelberry A.W., Gommer J., Ellis J., Brennen T.V., Collins B.H., Martin A.E., Ravindra K.V., Vikraman D.S., Sudan D.L. Posterior reversible encephalopathy syndrome independently associated with tacrolimus and sirolimus after multivisceral transplantation. American Journal of Transplantation 2013;13:808-810. http://dx.doi.org/10.1111/ajt.12061
- Saeed Bassam, Abou-Zor Najet, Amer Ziad, Kanani Issam, Hilal Mahmoud. Cyclosporin-A induced posterior reversible encephalopathy syndrome. Saudi Journal of Kidney Diseases and Transplantation 2008;19(3):439-442.
- Sweany Jon, Bartynski Walter, Boardman John "Recurrent" posterior reversible encephalopathy syndrome: report of 3 cases-Pres can strike twice! J Comput Assist Tomogr 2007;31:148-156.
- Kou R, Greif D, Michel T. Dephosphorylation of endothelial nitricoxide synthase by vascular endothelial growth factor. Implications for the vascular responses to cyclosporin A. J Biol Chem. 2002;277(33):29669. http://dx.doi.org/10.1074/jbc.M204519200
- 54. Beal MF. Mitochondrial dysfunction in neurodegenerative diseases. Biochem Biophys Acta. 1998;1366(1-2):211. http://dx.doi.org/10.1016/S0005-2728(98)00114-5
- Glusker P, Recht L, Lane B. Reversible posterior leukoencephalopathy syndrome and bevacizumab. N Engl J Med. 2006;354(9):980. http://dx.doi.org/10.1056/NEJMc052954
- Schwartz RB, Bravo SM, Klufas RA, Hsu L, Barnes PD, Robson CD, Antin JH.Cyclosporine neurotoxicity and its relationship to hypertensive encephalopathy: CT and MR findings in 16 cases. AJR Am J Roentgenol. 1995;165(3):627. http://dx.doi.org/10.2214/ajr.165.3.7645483
- 57. Philippe Grimbert, Christine Azema, Myriam Pastural, Djamel Dhamane, Philippe Remy, Laurent Salomon, Frederique Schrotgen, Christophe Baron and Philippe Lang. Tacrolimus (FK-506) induced severe and late encephalopathy in a renal transplant recipient. Nephrol Dial Transplant (1999) 14: 2489-2491. http://dx.doi.org/10.1093/ndt/14.10.2489