

Mediterranean Journal of Hematology and Infectious Diseases

Letter to the Editor

Successful Treatment of De Novo Acute Myeloid Leukemia-Associated Aortitis by Induction Chemotherapy Alone

Keywords: Acute myeloid leukaemia, AML, Aortitis, Vasculitis, Systemic inflammatory or autoimmune disease, Intensive induction chemotherapy.

Published: March 01, 2024 Received: December 04, 2023 Accepted: February 09, 2024

Citation: Tauveron--Jalenques U., Grobost V., Magnin B., Moluçon-Chabrot C., Bay J.O., Tournilhac O., Guièze R. Successful treatment of de novo acute myeloid leukemia-associated aortitis by induction chemotherapy alone. Mediterr J Hematol Infect Dis 2024, 16(1): e2024025, DOI: http://dx.doi.org/10.4084/MJHID.2024.025

This is an Open Access article distributed under the terms of the Creative Commons Attribution License (https://creativecommons.org/licenses/by-nc/4.0), which permits unrestricted use, distribution, and reproduction in any medium, provided the original work is properly cited.

To the editor.

A 42-year-old woman presented to the emergency department for a seven-day history of lumbar pain and night fever. On admission, she was febrile at 38.2°C. Associated symptoms included cough, dyspnoea on exertion, and left scapular pain. Physical examination showed sinus tachycardia and a single lingual aphtha. All peripheral pulses were well palpable with no headache, visual loss, focal neurological deficit, signs of polymyalgia rheumatica, history of chondritis, peripheral lymphadenopathy, and splenomegaly. Laboratory studies showed a white blood cell count of 46.67 x 10⁹/L, including 66% of myeloid blasts; haemoglobin was 80 g/L, platelet count was 124 x 10⁹/L, and C-reactive protein was 386 mg/L. Creatinine level, electrolytes, and bilirubin were within normal range. The thoracic-abdominopelvic CT scan showed a wall thickening (arrows) of the aortic arch (Figure 1 A), the proximal left subclavian artery (Figure 1 B), and the abdominal aorta (Figure 1 C) and a periaortic fat stranding (Figure 1 C, arrowhead) evocative of a panaortitis. A mild left pleural effusion was also detected. The bone marrow aspiration showed 87% of M1 myeloid blasts, confirming the diagnosis of acute myeloblastic leukaemia (AML) without maturation. Further examinations revealed normal cytogenetics (karyotype and chromosome 8 in situ hybridization) and mutations of the NPMI, DNMT3A, IDH2 R140Q, KIT D816V, and CEBPA-bZip genes with variant allele frequencies of 32%, 42%, 38%, 17%, and 2% respectively. All complementary laboratory tests (blood cultures, Coxiella burnetii and Treponema pallidum, interferon-y release assay, antinuclear, anti-neutrophil cytoplasmic and anti-CCP antibodies, rheumatoid factor, IgG4 antibodies) were negative, rendering alternative aetiologies of aortitis highly unlikely. All this led to the final diagnosis of de novo NPM1-mutated AML associated with paraneoplastic aortitis. The patient received induction chemotherapy with idarubicin 9mg/m²/day from day 1 to day 5 and cytarabine 200mg/m²/day from day 1 to day 7 according to the experimental arm of the BIG-1 trial (registration number: NCT02416388). The initial symptoms receded on day 10 of the induction therapy. A CT scan performed on day 13 showed a complete disappearance of the aortitis (**Figure 1 D-F**). A post-induction evaluation performed on day 38 demonstrated complete remission (CR) with *NPM1*-based minimal residual disease at 0.087%.

Discussion. The association between aortitis and myelodysplastic neoplasms (MDS) chronic or myelomonocytic leukaemia (CMML) well documented,1 whereas the co-occurrence of aortitis and de novo AML is extremely rare: to our knowledge, only three certain cases have been reported so far. All three were characterized by exclusive abdominal aorta involvement,^{2,3,4} whereas in our case, the patient presented with panaortitis. The pathophysiology of this association is unknown. One can speculate that abnormal expression of antigens by AML blasts could stimulate immune dysregulation (particularly dendritic cells and T lymphocytes), leading to the development of vessel wall inflammation, similar to what is described in MDS.⁵

MDS or CMML-associated large vessel vasculitis often benefits from treatment with corticosteroids (CS); however, CS dependency or refractoriness is a frequent eventuality. 1,6,7 In two of the three published cases of AML-associated aortitis, precise information about the patient's management is available. In both cases, a treatment with CS for the inflammatory disorder was associated with AML induction therapy. In the acute promyelocytic leukaemia (APL) associated case, the authors indicate that treatment led to "amelioration of the patient" and CR of APL; in the second case,

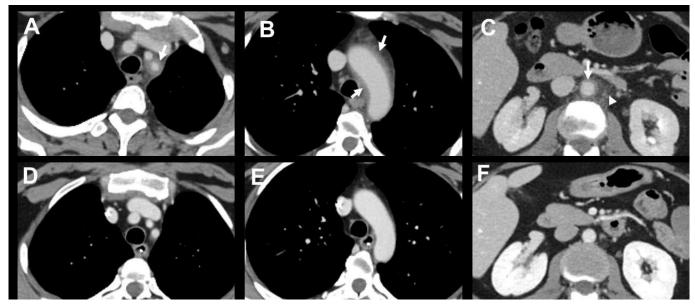

Figure 1. CT scan: panaortitis before chemotherapy (A-C). Complete resolution of abnormalities after chemotherapy (D-F).

inflammatory manifestations and early death due to acute coronary syndrome.² In the case of our patient, we chose the sole induction chemotherapy regimen, which

led to both early and total disappearance of the aortitis and CR of AML, thus confirming the hypothesis of AML-associated paraneoplastic aortitis.

Urbain Tauveron--Jalenques¹, Vincent Grobost², Benoît Magnin³, Cécile Moluçon-Chabrot¹, Jacques-Olivier Bay^{1,4}, Olivier Tournilhac^{1,4} and Romain Guièze^{1,4}.

Competing interests: The authors declare no conflict of Interest.

Correspondence to: Urbain Tauveron--Jalenques, Cellular Therapy and Clinical Haematology Departement, Clermont-Ferrand University Hospital, 1 Rue Lucie et Raymond Aubrac, Clermont-Ferrand, 63003, France; E-mail: utauveron-jalenques@chu-clermontferrand.fr

References:

- Roupie AL, de Boysson H, Thietart S et al. Giant-cell arteritis associated with myelodysplastic syndrome: French multicenter case control study and literature review. Autoimmun Rev. 2020 Feb;19(2):102446. https://doi.org/10.1016/j.autrev.2019.102446
 PMid:31838164
- Attias D, Laor R, Zuckermann E et al. Acute neutrophilic myositis in Sweet's syndrome: late phase transformation into fibrosing myositis and panniculitis. Hum Pathol. 1995 Jun;26(6):687-90. https://doi.org/10.1016/0046-8177(95)90177-9 PMid:7774902
- Haidar NA, Ayvazian HJ, Farhat F. AML-214: case report: A rare case presentation and detection of acute promyelocytic leukemia. Clinical Lymphoma, Myeloma and Leukemia. 2021;S292. https://doi.org/10.1016/S2152-2650(21)01698-0
- Ireifej B, Freijat M, Song D et al. Aortitis presenting as acute myeloid leukemia - A case report. Ann Med Surg (Lond). 2022 Jul 31;80:104255. https://doi.org/10.1016/j.amsu.2022.104255

- PMid:36045831 PMCid:PMC9422307
- Kouroukli O, Symeonidis A, Foukas P et al. Bone Marrow Immune Microenvironment in Myelodysplastic Syndromes. Cancers (Basel). 2022 Nov 17;14(22):5656.
 - https://doi.org/10.3390/cancers14225656 PMid:36428749 PMCid:PMC9688609
- Mekinian A, Grignano E, Braun T et al. Systemic inflammatory and autoimmune manifestations associated with myelodysplastic syndromes and chronic myelomonocytic leukaemia: a French multicentre retrospective study. Rheumatology (Oxford). 2016 Feb;55(2):291-300. https://doi.org/10.1093/rheumatology/kev294 PMid:26350487
- Roupie AL, Guedon A, Terrier B et al. Vasculitis associated with myelodysplastic syndrome and chronic myelomonocytic leukemia: French multicenter case-control study. Semin Arthritis Rheum. 2020 Oct;50(5):879-884. https://doi.org/10.1016/j.semarthrit.2020.07.002

¹ Cellular Therapy and Clinical Haematology Department, Clermont-Ferrand University Hospital, Clermont Ferrand, France.

² Internal Medicine Department, Clermont-Ferrand University Hospital, Clermont Ferrand, France.

³ Department of Radiology, Clermont-Ferrand University Hospital, Clermont Ferrand, France.

⁴ EA7453 (CHELTER), Clermont Auvergne University, Clermont-Ferrand, France.